



Day 1 Patient was treated with conventional products for 14 days.  
Wounds deteriorated and became septic.  
SeptiCure® Burn Dressing treatment prescribed as from day 16.



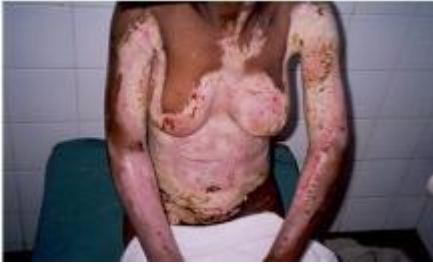

Day 1. Theatre desloughing had been attempted.  
Oedema could not be lifted.  
All burn area turned septic.  
SeptiCure® Burn Dressing treatment commenced after theatre desloughing.



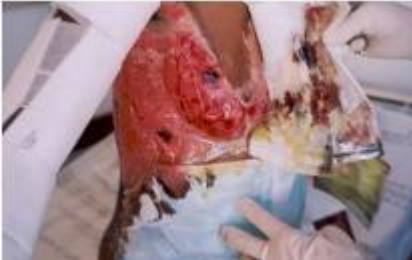

Day 3. 120 cc slough removed in 24 hours.  
Pseudomonas aerogenes visible as green slough is lifted by SeptiCure® Burn Dressings.





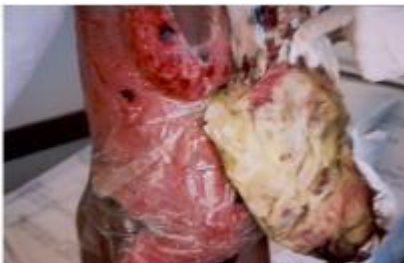

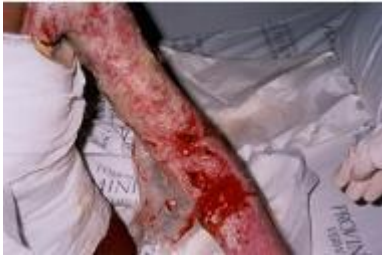

Day 4



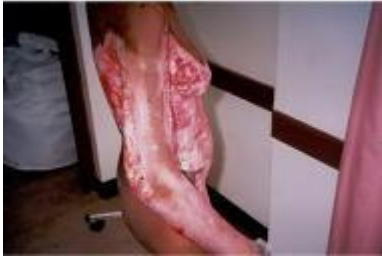

Day 4



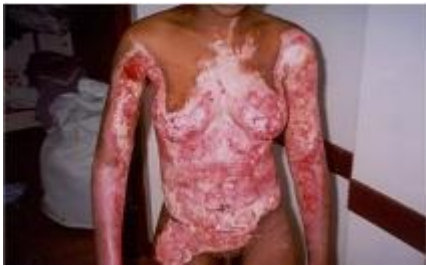

Day 4



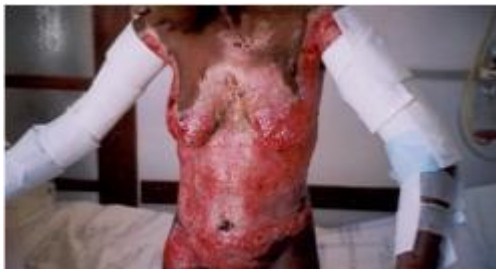

Day 8



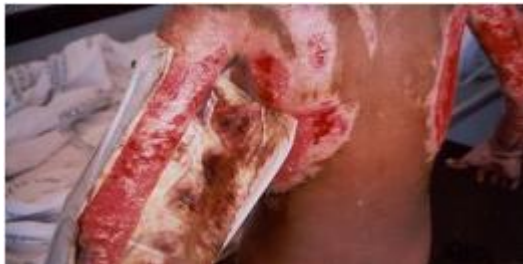

Day 8



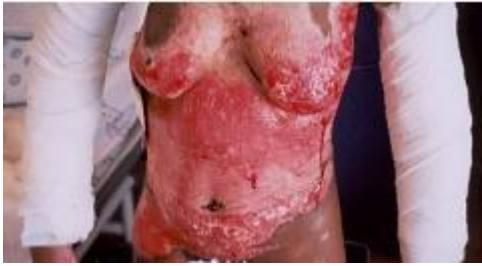

Day 8

Skin graft performed over granulating areas.